

Dosimetric Results of Postoperative Tomodirect Radiotherapy of Keloid on Ear Cartilage

Fatma TEKE, Mehmet Hakan DOĞAN, Caferi Tayyar SELÇUK

Department of Radiation Oncology, Dicle University, Diyarbakır-Turkey

In radiotherapy following surgical excision of a keloid, radiation has been delivered using various techniques, doses, and fractions. TomoDirect (TD) is a static delivery mode of TomoTherapy (Accuray, Sunnyvale, CA, USA), allowing for the use of a fixed gantry angle in place of rotational beam delivery. Described in the present report is the first instance of TD used for postoperative radiotherapy of keloid scar. A 21-year-old woman presented with keloid scar that had developed and gradually progressed on the left ear cartilage following a piercing 2 years prior. The patient underwent TD radiotherapy with 2 tangential beams 33 hours after excision. Dose to planning target volume (PTV) was 15 Gy in 3 fractions of 5.0 Gy daily, every other day, and V95 was 100%. Mean dose of left parotid was 0.21 Gy, and maximum doses of brain and left lens were 0.34 Gy and 0.02 Gy, respectively. Optimal dose and technique for safe and effective postoperative keloid radiation therapy are unclear and depend upon keloid area and size. Treatment of keloid on ear or other sites with TD radiotherapy may be an optimal strategy.

Keywords: TomoDirect; keloid scar; radiotherapy.

Copyright © 2016, Turkish Society for Radiation Oncology

Introduction

Keloids are fibroma-like lesions characterized by progressive fibrosis arising from abnormal healing response to skin injury, and do not spontaneously regress.[1] Keloids most frequently occur on the ear lobe. Radiotherapy following surgical excision of a keloid is a treatment modality widely used to prevent regrowth of the tissue, and the radiation has been delivered using various techniques, doses, and fractions, including external-beam radiotherapy with electrons, low- or high-dose-rate brachytherapy, or Sr-90 brachytherapy.[2–6] TomoDirect (TD) is a static delivery mode of TomoTherapy (Accuray, Sunnyvale, CA, USA), allowing for the use of a fixed gantry angle in place of rotational beam delivery. Described in the present report is the first instance of

Received: February 9, 2016 Accepted: March 9, 2016 Accessible online at: www.onkder.org TD postoperative radiotherapy of keloid scar. Written informed consent was obtained.

Case Report

In December 2015, a 21-year-old woman presented with a keloid scar that had developed and gradually progressed on the cartilage of the left ear following a piercing 2 years prior (Figure 1a). The lesion was approximately 18×15 mm. The patient underwent therapeutic scar excision (Figure 1b), and upon reexamination 24 hours after surgery, the incision site was marked with fiducial markers. The patient was immobilized with a thermoplastic head mask and underwent computed tomography (CT) simulation with 3-mm slice spac-

Dr. Fatma TEKE Dicle Üniversitesi, Radyasyon Onkolojisi Anabilim Dalı Diyarbakır-Turkey E-mail: doktorfatmateke@gmail.com

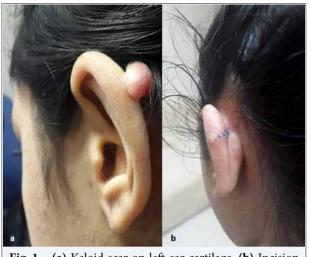

Fig. 1. (a) Keloid scar on left ear cartilage. (b) Incision site 24 hours after surgery.

ing, preliminary to radiotherapy. The incision site, as the clinical target volume (CTV), CTV+ 1 mm as the planning target volume (PTV), and the brain, left parotid gland, and left lens, as the organs at risk, were defined and contoured. Dose to PTV was prescribed as 15 Gy in 3 fractions of 5.0 Gy daily, every other day. Beam angles were arranged to cover CTV and to minimize doses to normal critical structures. TD plan was developed to include a 5.048-cm fixed field, a pitch of 0.5, and a modulation factor of 2.0. External beam radiation

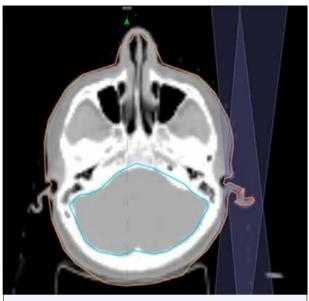

Fig. 2. TomoDirect plan with 2 tangential beams.

therapy (EBRT) was administered using 2 TD tangential beams with 6-MV photon (Figure 2). Time interval between surgery and radiotherapy was 33 hours. Minimum, maximum, and mean doses of PTV were 14.61 Gy, 16.97 Gy, and 15.67 Gy, respectively (Figure 3). V95 (the percentage of target volume receiving \geq 95% of prescribed dose) was 100%. Mean dose of left parotid was 0.21 Gy, and maximum doses of brain and left lens were

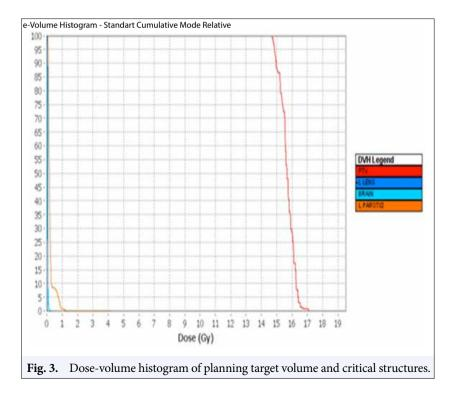

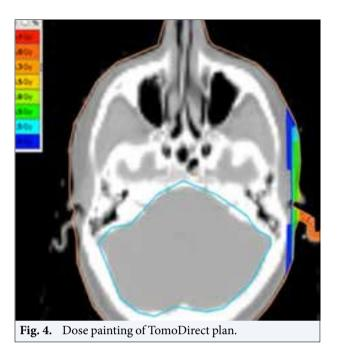

0.34 Gy and 0.02 Gy, respectively (Figure 4). No acute side effect of radiation was observed upon examination following radiation therapy.

Discussion

Radiotherapy following surgical excision is a widely used treatment modality because keloid scars are particularly refractory to most other therapeutic modalities. The radiation has been delivered with various techniques, doses, and fractions. Ogawa et al.[7] postoperatively treated patients with electron-beam irradiation. Rösler et al.[8] used low-energy x-rays, strontium 90, or electrons. Lo et al.[9] used single-fraction radiation with variable doses and electron energies ranging from 1.5 to 3.5 MeV. Optimal dose fractionation schedule, radiotherapy energy, and time interval between surgery and radiotherapy have yet to be confirmed. Ogawa et al.[11] suggested that postoperative radiation therapy of 10 to 20 Gy delivered as 5 Gy per fraction are safe and efficient means of keloid treatment in adult patients. In a dose-effect analysis, Kal and Veen[10] concluded that recurrence rate was <10% when biologically effective dose values were higher than 30 Gy, and that radiation treatment should be administered within 2 days of surgery. In the present case, radiation therapy was performed with 15 Gy in 3 fractions, 33 hours after excision. In a review, Flickinger[11] reported that postoperative EBRT had been performed with 45-100 kV x-rays in 27.0% of cases, 1.5-9 MeV electrons in 26.5%, 120-250-kV x-rays in 11.1%, Sr-90 in 4.7%, and Co-60 in 1.9% of cases. It was concluded that lower rates of resected keloid recurrence followed deeper-penetrating radiotherapy such as electron or Co-60. By using 6-MV-based TD technique, better local control and lower dose to normal structures was achieved in the present case, as was excellent target dose coverage, with almost no dose to surrounding tissues.

Conclusion

Optimal dose and technique for safe and effective postoperative radiation therapy are unclear, and depend upon keloid area and size. TD radiotherapy may be the optimal treatment of keloid scar on the ear or other sites. However, large, randomized, controlled trials are necessary to determine optimal dose fractionation and technique.

Disclosure Statement

The authors declare no conflicts of interest.

References

- 1. Arıcan A, Özsaran Z, Yalman D, Anacak Y, Haydaroğlu A. Evaluation of four ear and ear lobe keloid cases treated with postoperative brachytherapy. Türk Onkoloji Dergisi 1998;13(4):160–2.
- Kim K, Son D, Kim J. Radiation Therapy Following Total Keloidectomy: A Retrospective Study over 11 Years. Arch Plast Surg 2015;42(5):588–95.
- Shen J, Lian X, Sun Y, Wang X, Hu K, Hou X, et al. Hypofractionated electron-beam radiation therapy for keloids: retrospective study of 568 cases with 834 lesions. J Radiat Res 2015;56(5):811–7.
- 4. Sobec R, Dobreanu C, Fodor L, Şomcutean A, Ţichil I, Cosgarea M. Ear keloids: a review and update of treatment options. Clujul Med 2013;86(4):313–7.
- van Leeuwen MC, Stokmans SC, Bulstra AE, Meijer OW, Heymans MW, Ket JC, et al. Surgical Excision with Adjuvant Irradiation for Treatment of Keloid Scars: A Systematic Review. Plast Reconstr Surg Glob Open 2015;3(7):e440.
- 6. Huhn JL, Johnson EL, St Clair W. Adjuvant radiation of bilateral postauricular keloids: an illustration of technique. Med Dosim 2007;32(4):278–80.
- Ogawa R, Mitsuhashi K, Hyakusoku H, Miyashita T. Postoperative electron-beam irradiation therapy for keloids and hypertrophic scars: retrospective study of 147 cases followed for more than 18 months. Plast Re-

constr Surg 2003;111(2):547-55.

- 8. Rösler HP, Zapf S, Kuffner HD, Wissen-Siegert I, Kutzner J. Radiotherapy in scar-induced keloid. [Article in German] Fortschr Med 1993;111(4):46–9. [Abstract]
- 9. Lo TC, Seckel BR, Salzman FA, Wright KA. Singledose electron beam irradiation in treatment and prevention of keloids and hypertrophic scars. Radiother

Oncol 1990;19(3):267-72.

- Kal HB, Veen RE. Biologically effective doses of postoperative radiotherapy in the prevention of keloids. Dose-effect relationship. Strahlenther Onkol 2005;181(11):717–23.
- 11. Flickinger JC. A radiobiological analysis of multicenter data for postoperative keloid radiotherapy. Int J Radiat Oncol Biol Phys 2011;79(4):1164–70.