

Comparison of Core Biopsy and Excision Materials in Terms of Histological Type, Histological Grade, Hormone Receptors, and Human Epidermal Growth Factor Receptor 2 Expression in Invasive Breast Carcinomas

🔟 Emel DEMİRHAN ONAYGİL,¹ 🕩 Hale DEMİR,² 🕩 Şennur İLVAN³

¹Department of Pathology, Helios Klinikum Emil von Behring, Berlin-*Germany* ²Department of Pathology, Amasya University Faculty of Medicine, Amasya-*Türkiye* ³Department of Pathology, Istanbul University-Cerrahpasa, Cerrahpasa Faculty of Medicine, Istanbul-*Türkiye*

OBJECTIVE

Pre-operative diagnosis using core biopsy (CB) is one of the goals of the current approach for breast cancer, to learn the biological behavior of the tumor and reduce the costs by appropriate treatment planning.

METHODS

The histologic type, grade, estrogen receptor (ER), progesterone receptor (PR), and human epidermal growth factor receptor 2 (HER2) status of 201 patients were recorded for both the CB and excision specimens and compared with each other.

RESULTS

When we compared both materials, we found 89% concordance for histologic type and 75% for grade. There was a strong concordance for ER, PR, and HER2 status (96%, 89%, and 96%, respectively).

CONCLUSION

Higher rates of ER, PR, and HER2 positivity in core biopsies may be related to easier fixation, shorter unfixed time, or taking the CB from the tumor periphery. The CB is a reliable tool for pre-operative diagnosis and management of the breast cancer treatment. However, because of the CB may not represent the entire tumor, final decision for histologic type and grade should be made on excision specimens. Although it is low, the discordance rates in terms of hormone receptor (HR) and HER2 expression between two materials should be considered. If there is a discordance between histological type/grade and HR/HER2 status, especially in HR and HER2 negative cases, these studies should be repeated in the excision material. Internal and external controls should be used during immunohistochemical study, attention should be paid during fixation.

Keywords: Breast; core biopsy; grade; HER2; histological type; hormone receptor. Copyright © 2022, Turkish Society for Radiation Oncology

Introduction

The breast cancer constitutes 31% of cancers in women and 17-18% of cancer-related deaths.[1] In breast cancer, hormone receptors (HR) and human epidermal

Received: November 21, 2021 Accepted: May 12, 2022 Online: June 01, 2022

Accessible online at: www.onkder.org **OPEN ACCESS** This work is licensed under a

OPEN ACCESS This work is licensed under a Creative Commons Attribution-NonCommercial 4.0 International License.



growth factor receptor 2 (HER2) expressions are the most important markers in patient-focused therapy. Due to the heterogeneous behavior of the disease, the current treatment guidelines are primarily based on HR status. The United States National Comprehensive

Dr. Hale DEMİR Amasya Üniversitesi Tıp Fakültesi, Patoloji Anabilim Dalı, Amasya-Türkiye E-mail: patdrhd1@hotmail.com Cancer Network guideline suggests determining the status of estrogen receptor (ER) and progesterone receptor (PR) in all primary invasive breast cancers, regardless of patient age, axillary lymph node status or adjuvant chemotherapy history.[2]

Pre-operative diagnosis using core biopsy (CB) is one of the goals of the current approach for breast cancer. Thus, it is aimed to learn the biological behavior of the tumor preoperatively and reduce the costs by appropriate treatment planning.[3] Tumor histology, grade, and expression of various prognostic markers can be determined by CB preoperatively. Thus, systemic chemotherapy and hormonal treatment decisions can be made and prognosis can be predicted.[4-6]

In the literature, the concordance rate of biomarker expressions of tumors between CB and excision materials (EM) has been reported to be 90% or more. Therefore, not to study the tumor markers in EM in patients whose tumor markers have been determined in CB is seen as a cost-saving practice. However, the number of studies about this subject and the number of patients studied are not sufficient.[4-8] It was reported that further studies with larger series are needed to optimize the approach to breast cancer patients.[9-14]

In this study, by comparing CB and EM of breast cancer patients in terms of histological type, grade, ER, PR, and HER2 expression status, we aimed to determine the concordance rates between two methods and to contribute to the determination of optimal treatment approach.

Materials and Methods

Patient Selection and Determination of Clinicopathological Parameters

The study was approved by a Local University Ethics Committee (No: A-36, Date: 02.09.2014).

The study included 201 patients who were diagnosed as invasive breast cancer using CB and then were performed mastectomy/partial mastectomy in a university hospital, between 2010 and 2013. The time between CB and excision ranged from 2 weeks to 1 month. Patients who received neoadjuvant therapy were excluded from the study.

In 78 cases, immunohistochemical ER, PR, HER2 study, and SISH method had already been applied in both CB and EM during routine pathological evaluation. In the remaining 123 patients, these studies had been performed to only one material. For the latter, immunohistochemistry (IHC) and SISH methods were performed during the study. Patient age, gender, grade, histological type, ER, PR, HER2 status, and SISH results were recorded for each cases. The WHO-2019 classification was used for histopathological classification.[15] Histological grading was performed according to the modified Bloom-Richardson system.[16]

Immunohistochemical Staining

Three µm thick sections obtained from tissues fixed with 10% buffered formalin and embedded in paraffin blocks and transferred into positively charged slides. IHC was performed by an automated staining device (Ventana Benchmark XT, Ventana Medical Systems, Tucson, Arizona). A ready kit (ultraView Universal DAB Detection Kit, Ventana Medical Systems, Tucson, Arizona) containing biotin-free HPR multimer-based hydrogen peroxide substrate and 3,3'-diaminobenzidine tetrahydrochloride chromogen was used. 1/400 dilution for ER (Thermo; clone SP1); 1/100 dilution for PR (Biocare; clone SP2); and 1/100 dilution for HER2 (Thermo; clone SP3) were applied. It was completed using hematoxylin and bluing solution, and the process was terminated after dehydration and xylene stages.

Interpretation of IHC

ER, PR, and HER2 expressions were evaluated according to the CAP protocol. For ER and PR, 1% and above staining was considered positive.[17] The percentage of stained cells and staining intensity were recorded.

For HER2, no staining in invasive tumor cell membranes or $\leq 10\%$ very weak, hardly visible, and incomplete membranous staining was scored as 0; >10% very weak, hardly visible, and incomplete membranous staining was scored as 1+; >10% incomplete and/ or weak-moderate, complete membranous staining or $\leq 10\%$ complete, strong membranous staining was scored as 2+; >10% complete, strong membranous staining was scored as 3+.[17] SISH method, which shows HER2 gene amplification on chromosome 17, was studied in cases with score 2+.

Silver In Situ Hybridization (SISH)

SISH procedure was performed by the automated device (Ventana Benchmark XT, Ventana Medical Systems, Tucson, Arizona). SISH detection kit, double probes showing HER2, and chromosome 17 (HER2 probe and Cr17 probe) were used.

Signals in the nuclei of a total of 40 cells were counted with $\times 100$ immersion in areas that meet the

scoring criteria. The HER2/chromosome 17 ratio was recorded using ASCO/CAP protocol.[18]

Statistical Analysis

Statistical Package for the Social Sciences (SPSS) 21.0 (SPSS, version 21.0, SPSS Inc., Chicago, Illinois) was used for statistical analysis. Kappa coefficient and concordance rate were calculated to evaluate the concordance between two methods. Kappa coefficient valued between 0 and 1 (0.93-1.00: Excellent; 0.81-0.92: Very well; 0.61-0.80: Well; 0.41-0.60: Moderate; 0.21-0.40: Below the middle, and 0.01-0.20: Poor concordance).[19] Pearson's Chi-square test and Fisher's exact test were used to compare qualitative data. Independent samples t-test was used to compare quantitative data. The results were evaluated at 95% confidence interval and p<0.05 significance level.

Results

Patients

The study included 201 cases (two males and 199 females). The mean age was 55 (31-90). These cases diagnosed for invasive breast carcinoma of no special type (IBC-NST), invasive lobular carcinoma (ILC), mucinous carcinoma (MC), invasive micropapillary carcinoma (IMPC), tubular carcinoma, metaplastic carcinoma, and mixed type carcinoma.

Comparison of Histological Type in CB and EM

Comparison of the histological types between two methods is summarized in Tables 1 and 2. The overall concordance rate was 89% (179 of 201 cases), moderate, and significant (kappa: 0.597, p=0.000).

Twelve cases reported as IBC-NST in CB were diagnosed as mixed type carcinoma with EM (Fig. 1). One case diagnosed as IMPC and two cases diagnosed as MC in CB were evaluated as mixed type carcinoma in EM. MC component was added in EM of one case which was diagnosed as mixed type carcinoma in CB. Three patients who were diagnosed as mixed type carcinoma in CB were diagnosed as IBC-NST in EM.

Comparison of Histological Grade in CB and EM

Comparison of the histological grades between two methods is summarized in Tables 1 and 3. The concordance rate was 75% (150 of 201 patients), the concordance was moderate and significant (kappa: 0.433, p=0.000).

Comparison of ER Status in CB and EM

Comparison of ER status and staining intensities between two methods is summarized in Tables 1 and

Table 1Comparison of the tumor characteristics in core
biopsy and excision materials

Parameter		ore opsy	Excision materials		
	n	%	n	%	
Histological type					
IBC-NST	171	85.1	162	80.6	
ILC	13	6.4	9	4.5	
MC	4	2.0	2	1	
Tubular carcinoma	1	0.5	1	0.5	
IMPC	1	0.5	-	-	
Metaplastic carcinoma	1	0.5	1	0.5	
Mixed type carcinoma	10	5.0	26	12.9	
IBC-NST+ILC	6		14		
IBC-NST+MC	2		5		
IBC-NST+IMPC	2		3		
MC+IMPC	-		1		
IBC-NST+MC+IMPC	-		2		
IBC-NST+ILC+IMPC	-		1		
Histological grade					
1	9	4.5	5	2.5	
Ш	158	78.5	126	62.5	
III	34	17	70	35	
Estrogen receptor					
Positive	162	80.6	156	77.6	
Weak	4	2.5	16	10.3	
Moderate	44	27.1	50	32.1	
Strong	114	70.4	90	57.7	
Negative	39	19.4	45	22.4	
Progesterone receptor					
Positive	139	69.2	135	67.2	
Weak	18	12.9	11	8.1	
Moderate	31	22.3	31	23	
Strong	90	64.8	93	68.9	
Negative	62	30.8	66	32.8	
HER2 score (IHC)					
Score 0	77	38.3	50	24.9	
Score 1+	60	29.9	63	31.3	
Score 2+	24	11.9	58	28.9	
Score 3+	40	19.9	30	14.9	
HER2 score (IHC+SISH)					
Positive	44	21.9	37	18.4	
Negative	157	78.1	164	81.6	
Total	201	100	201	100	

IBC-NST: Invasive breast carcinoma of no special type; ILC: Invasive lobular carcinoma; MC: Mucinous carcinoma; IMPC: Invasive micropapillary carcinoma; IHC: Immunohistochemistry; SISH: Silver *in situ* hybridization

4. The concordance rate was 96% (193 of 201 cases), the concordance was very well and significant (kappa: 0.880, p=0.000).

The mean ER staining percentage of ER positive cases was 81.4% (±18) in CBs and was 74.7% (±23.2) in

	Excision material								
	Carcinoma type	IBC-NST	ILC	МС	IMPC	Tubular carcinoma	Metaplastic carcinoma	Mixed type	Total
Core biopsy	IBC-NST	159 (98%)	0	0	0	0	0	12	171
	ILC	0	9 (100%)	0	0	0	0	4	13
	MC	0	0	2 (100%)	0	0	0	2	4
	IMPC	0	0	0	0	0	0	1	1
	Tubular carcinoma	0	0	0	0	1 (100%)	0	0	1
	Metaplastic carcinoma	0	0	0	0	0	1 (100%)	0	1
	Mixed type	3	0	0	0	0	0	7 (27%)	10
	Total	162	9	2	0	1	1	26	201

Table 2 Comparison of the core biopsy and excision materials in terms of the histological type of the tumor

In the table, bold fonts show the concordant results and the accordance rates are given in parentheses. IBC-NST: Invasive breast carcinoma of no special type; ILC: Invasive lobular carcinoma; MC: Mucinous carcinoma; IMPC: Invasive micropapillary carcinoma

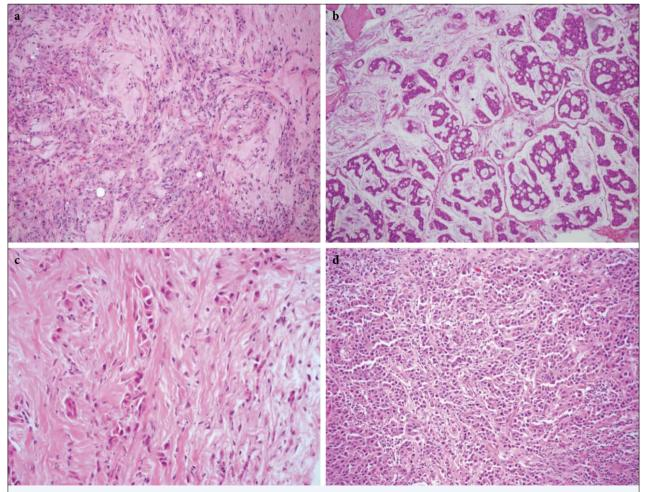

Fig. 1. (a, b) A case of mixed type carcinoma, (a) invasive breast carcinoma of no special type (IBC-NST) component sampled by core biopsy ×200, (b) mucinous carcinoma component of mixed type carcinoma in excision material ×100). (c, d) A case of IBC-NST, (c) in core biopsy, carcinoma cells were trapped in the stroma, formed single cell rows and mimicked invasive lobuler carcinoma ×400, (d) IBC-NST in the excision material, ×200).

Table 3

	tumor grade i materials	n the core l	piopsy and	l excis	ion		
Excision material grade		Core biopsy grade					
	I	Ш	ш	Total			
1	4 (80%)	1	0	5	0.433		
Ш	4	117 (92 %)	5	126			
III	1	40	29 (41%)	70			
Total	9	158	34	201			

Distribution of the cases according to the

In the table, bold fonts show the concordant results and the accordance rates are given in parentheses

EMs. The mean ER staining percentage in CBs was significantly higher than EMs (p=0.000). In terms of ER staining intensity, the concordance rate was 68% (106 of 155 cases), concordance was below the middle and significant (kappa: 0.371, p=0.000).

Comparison of PR Status in CB and EM

Comparison of PR status and staining intensities between two methods is summarized in Tables 1 and 4. The concordance rate was 89% (179 of 201 cases), the concordance was well and significant (kappa: 0.748, p=0.000).

The mean PR staining percentage of PR positive cases was 60%, 7 (\pm 32.5) in CBs and was 59.9% (\pm 30.1) in EMs. There was no significant difference between two methods in terms of mean PR staining percentage (p=0.824). In terms of PR staining intensity, the concordance rate was 65% (82 of 126 cases), concordance was below the middle and significant (kappa: 0.262, p=0.000).

Comparison of HER2 Status in CB and EM

HER2 expression status between two methods is summarized in Tables 1 and 4.

When HER2 expressions were classified as score 0, 1+, 2+, and 3+, the concordance rate was 57% (114 of 201 cases), the concordance was moderate and significant (kappa:0.421, p=0.000). SISH was studied for EMs of the cases with score 3+ in CB but 2+ in EM; HER2 amplification was detected in six of 11 cases. In one case whose HER2 score was 2+ in CB but 3+ in EM, SISH result of the CB was positive. There was no amplification in the other cases with suspicious HER2 positivity.

When HER2 results were reported as positive, suspicious, and negative, the concordance rate was 73% (147 of 201 cases), the concordance was moderate and significant (kappa: 0.514, p=0.000).

SISH was applied to all suspected cases and results were as follow: In CB, positive in 1 (4%) and negative in 23 (96%) of 24 cases; in the EM, positive in 6 (10%) and negative in 52 (90%) of 58 cases.

When immunohistochemical HER2 study and SISH results were evaluated together, the concordance rate was 96% (192 of 201 patients), the concordance was very well (85.8%) and significant (kappa: 0.861, p=0.000).

Discussion

At present, the CB is an important method for pre-operative diagnosis and has high sensitivity and specificity rates reaching up to 97-99% in detecting breast cancer.[20,21] Since the tumor tissue obtained by CB is usually sufficient, many centers apply routine IHC to this tissue. The results are used to determine the treatment plan.[22] Endocrine treatment is preferred in patients with positive ER and PR, because it is safe and effective.[23] Transtuzumab is used as standard treatment in HER2-positive patients.[24] Chemotherapy can also be an effective treatment option in HRnegative or HER2-positive cases.[25]

IHC applied to CB is usually accepted accurate and it is not studied again in EM to reduce the cost.[14] The question is, considering the tumor heterogeneity and the small amount of tissue obtained by CB, whether the tumor grade and immunohistochemical profile evaluated in CB reflect the entire tumor. The ASCO/CAP guideline supports to study of tumor markers to CB with sufficient number and size, but if the results are inconsistent with the histopathological characteristics or the tissue is not prepared as recommended in the guideline, IHC is recommended to be repeated in EM.[18,26]

In our series of 201 cases, in terms of histological type, the concordance between two methods was 89%. The concordance rate was 100% in ILC, MC, tubular carcinoma, and metaplastic carcinoma, 98% in IBC-NST, and 27% in mixed type carcinoma. In similar studies, it was reported that this concordance was highest in IBC-NST and metaplastic carcinomas; however, the rates are decreased to 14% in mixed type carcinomas.[10,12] In a study, the overall concordance was 73.6%, and the concordance rates were 82% in IBC-NST, 30% in ILC, 50% in MC, and 25% in mixed-type carcinoma.[10] Greer et al.[12] found the overall concordance as 81%, and the concordance rates were 96% in IBC-NST, 77% in ILC, 100% in metaplastic carcinoma, and 14% in mixed type carcinoma.

Park et al.[5] investigated the accuracy of CB in breast carcinomas and found that the average number of cores required to ensure 100% concordance in tu-

Table 4

Comparison of the core biopsy and excision materials ER status and staining intensities, PR status and staining intensities, immunohistochemical HER2 results and HER2 status according to both IHC and SISH methods

Excision material ER		Kappa valu				
	Negati	ve	Positive T		otal	
Negative	38 (84%)		7		45	0.880
Positive	1		155 (99%)	1	56	
Fotal	39		162	2	01	
Excision material ER intensity						
	Weak	Moderate	oderate Strong		ng Total	
Veak	2	9	5		16	0.371
Noderate	2	23	:	25	50	
trong	0	8	1	81	89	
otal	4	40	1	11	155	
excision material PR		Core	e biopsy PR			
	Negative Positive Total					
Negative	53 (80%	%)	13	(56	0.748
Positive	9	-	126 (93%)	1	35	
lotal	62		139	2	01	
Excision material PR intensity						
	Weak	Moderate	Sti	ong	Total	
Veak	4	1		4	9	0.262
Noderate	2	12		14	28	
trong	9	14		56	89	
otal	15	27	:	84	126	
excision material HER2 (IHC)						
	Score 0	Score 1+	Score 2+	Score 3+	Total	
core 0	36 (72%)	8	6	0	50	0.421
core 1+	25	35 (56%)	3	0	63	
core 2+	16	17	14 (24%)	11	58	
core 3+	0	0	1	29 (97%)	30	
otal	77	60	24	40	201	
excision material HER2 (IHC)						
	Negative	Suspected	Po	Positive Total		
legative	104 (92%)	9		0	113	0.514
uspected	33	14 (24%)		11	58	
ositive	0	1	29	(97%)	30	
otal	137	24		40	201	
excision material HER2 (IHC+SISH)		Core biopsy	/ HER2 (IHC+S	ISH)		
	Negative		Positive		otal	
legative	156 (95%)		8		64	0.861
Positive	1		36 (97%)		37	
ōtal	157				201	

In the table, bold fonts show the accordant results and the accordance rates are given in parentheses. ER: Estrogen receptor; PR: Progesterone receptor; HER2: Human epidermal growth factor receptor 2; IHC: Immunohistochemistry; SISH: Silver *in situ* hybridization

mor type was 5.1. The number of cores taken in our center varies between 1 and 6.

When we evaluated the cases with discordance of histological type, we found that 12 IBC-NST, 1 IMPC,

and 2 MC cases according to the CB were diagnosed as mixed type carcinoma in EM. In one case which was diagnosed as mixed type carcinoma (IBC-NST+IMPC) by CB, MC component was also added in EM. Since it is not always possible to sample each component of heterogeneous tumors, in mixed type carcinomas, the diagnosis given by CB may be incomplete.[10,12]

Three cases diagnosed as mixed IBC-NST +ILC in CB were diagnosed as IBC-NST in EM. In revision, possibly depending on the artifact during taking biopsy, it was observed that the carcinoma cells were trapped in the stroma, formed single cell rows, and mimicked ILC in CB (Fig. 1). Similar diagnostic differences for mixed type carcinomas have been reported in the literature.[11,12]

In our study, the concordance rate in terms of grade between two methods was 75% and the concordance was moderate. The concordance rates were 80% for Grade I, 92% for Grade II, and 41% for Grade III tumors.

In total, 41 of 201 cases had higher tumor grade in EM. In these cases except one, the tumor grade increased from II to III. In one case, tumor grade changed to Grade III from Grade I. When it is revised, it was seen that the tumor was mixed type carcinoma consisting of MC and IBC-NST. Probably, due to the small tumor area sampling, only MC component was sampled by CB. Badoual et al. [10] found 73.1% concordance rate between CB and EM in terms of grade, in a series of 110 cases. They observed that the concordance rates were 78.5% and 79.6% in terms of tubular formation and pleomorphism, respectively, and this rate decreased to 60.2% in terms of mitotic index. They suggested that the discordance in terms of tubular formation and pleomorphism was dependent on tumor heterogeneity and the tumor area in CB was too small to give mitotic index. Park et al.[5] found that lower grade in CBs than EMs was associated with the lower calculation of mitotic index in CBs. In this study, when the average number of CBs was 5.1, the concordance rate between two methods was 80.8% for grade and 59.6% for mitotic index. As a result, they emphasized that five CBs were insufficient to accurately determine the grade. In other studies, the concordance rates between two methods in terms of grade varied between 63% and 77%.[9,11-13] Based on these results, it is necessary to evaluate the grade in EM for optimal treatment and prognosis.[2]

In our study, the concordance rate between two methods was 96% for ER and 89% for PR, similar to the literature. The reported rates ranged from 81% to 99%.[5,9,11,13,14,27] Compared to EM, ER staining percentage and intensity were higher in CB. One of the important factors explaining these findings is tissue fixation (cold ischemia time, type of fixative, and fixation time). The ASCO/CAP guideline recommends keeping cold ischemia time under 1 h for breast excisions.[26] Qiu et al.[28] fixed breast cancer samples using different fixation times and performed IHC by using the same clones, they showed that the staining scores of ER started to decrease in 2-8 h and PR in 1-8 h. As shown in this and similar studies, it is important to standardize the cold ischemia time to prevent the changes in the level of target protein expressions to which ER, PR, and HER2 antibodies can bind.[17,26,29] Formaldehyde permeates into the tissue at a rate of 1 mm/h, but tissue fixation is slower. Complete crosslink formation takes 24 h at room temperature and 18 h at 37oC. Tissue fixation time is the same, although the fixative permeates faster in smaller tissues.[14,30] ASCO/CAP recommends tissue fixation with 10% buffered formalin for at least 6 h.[26]

Alcohol, alcohol-based solutions (e.g. Carnoy's), acetone, and acidic fixatives (eg., Bouin's, and B5) are also used for tissue fixation. Since ER is degraded in acidic fixatives, they are not recommended by CAP. [17] Although alcohol-based fixatives and acetone are superior to formaldehyde in terms of preserving antigenicity, they lead to coagulation of tissue and are not recommended for routine usage.[30]

Another factor affecting the IHC is tissue processing. Prolonged using of alcohol solutions may cause insufficient dehydration of the tissue. Insufficient dehydration may cause poor or no staining. Some authors recommend changing the solutions at least once a week. [30] In our laboratory, automatic tissue processing device is used and solutions are renewed every week.

In our center, CBs are placed into formalin immediately, so fixation begins at the 0th min. Tissue processing is also performed the same day. EMs sent for frozen process are taken into formalin as soon as the process is over. For the others that kept in the operating room or refrigerated the time without fixation can sometimes extend up to 6 h. In case of delay, EMs are taken into formalin without sectioning and reaches to our laboratory the next day. In this case, formaldehyde penetration into the tissue center is insufficient and these areas are not fixed. In our department, EMs are divided into slices of 0.5-1 cm thickness to ensure formaldehyde penetration to the whole tissue, kept in formalin for 24 h, and sampled the next day and taken to the tissue processing device. Yıldız-Aktaş et al.[29] showed that ER and PR staining percentage and intensity of EMs significantly decreased when EMs kept more than 2 h at room temperature and 4 h refrigerated.

Another reason of higher ER expression in CBs is peripheral sampling. Douglas-Jones et al.[31] reported that ER expression is higher in the tumor periphery than in the center in breast tumors. They found that ER staining intensity decreased by approximately 2% per millimeter from the periphery to the center. It was emphasized that may be due increased biological activity and mitosis, as well as due to better fixation at periphery. Greer et al.[12] also compared the HR status between CB and EM and found stronger and higher positivity in CBs.

CAP recommends to use internal control (normal breast tissue) during ER evaluation to avoid false negative results. In CBs without normal cells, if ER is negative, the procedure must be repeated with another block or EM. Staining of the external control as expected indicates that IHC procedure is correct.

The histological type and grade are also important in the evaluation of ER; if ER is negative in low-grade tumors such as mucinous and tubular carcinoma, where it is expected to be positive, the study must be repeated.[17]

In our study, the concordance rate between two methods for PR was 89%, and it was lower than ER as in the literature. It is thought that this was related to the tumor heterogeneity and PR had more heterogeneous distribution than ER within the tumor.[10,13,32] Although there was no significant difference in terms of mean PR staining percentage, intensity of staining was higher in EMs. Greer et al.[12] showed that the concordance between CB and EM in terms of ER, PR, and HER2 decreased in heterogeneous tumors, and the concordance increased with the increased number of CB samples. In the study, PR positivity was detected in more cases in CBs compared to EMs. In many studies, a higher rate of PR positivity in CBs was found associated with rapid fixation and better formaldehyde permeation into the tissue.[28,29,32]

Immunohistochemical HER2 results may vary between laboratories and this discordance rate can increase up to 18-26%.[33,34] In our center, for CBs, we can successfully provide fixation conditions recommended in ASCO/CAP guideline. However, cold ischemia time for EMs may sometimes exceed 1 h.[18]

In our study, the concordance rate of immunohistochemical HER2 expression between CB and EM was 73%, moderately concordant and significant. The concordance rates were 97%, 24%, and 92% in positive, suspicious, and negative cases, respectively. HER2 was positive in 20% of CBs and 15% of EMs. We detected a higher rate of immunohistochemical HER2 positivity in CBs compared to EMs. Park et al.,[5] in a series of 104 cases, showed positive HER 2 staining in 22 CBs and 20 EMs but HER2 amplification was not searched. In our study, SISH method was applied to all patients with score 2+. When IHC and SISH results were evaluated together, concordance rate between two methods reached to 96%. In the previous studies, high concordance rates ranging from 86.5% to 100% in terms of HER2 positivity have been reported.[5,11-13]

The general opinion is that CB represents a very small part of the tumor. Especially, at multiple tumors and at the tumors larger than 4.5 cm, heterogeneity is higher, and CB does not reflect the entire tumor.[12,35-37] Greer et al.[12] showed that the concordance between CB and EM in terms of HER2 expression was worse than ER and PR in heterogeneous tumors, so they emphasized that HER2 study should be repeated in EM.

In our study, since the SISH method was applied only to cases with suspicious HER2 positive, the concordance between two methods could not be examined in terms of SISH. Shousha et al.[38] found 89% concordance between two methods in terms of SISH results, and suggested that 11% discordance was associated with tumor heterogeneity.

Limitations of the Study

In the current approach, Ki67 is routinely studied together with HR and HER2 in patients with breast cancer. However, since our study was retrospective and there were no Ki67 results for most cases in the pathology reports, core biopsies and EM could not be compared in terms of Ki67.

Conclusion

The factors such as fixation time, fixative type, decalcification, and solutions used in tissue processing affect the correct evaluation of the histological type and grade, IHC, and SISH methods. True antigen titrations are also important for IHC. Higher rates of ER, PR, and HER2 positivity in CBs may be related to easier fixation, shorter cold ischemia time, or peripheral sampling. The results show that CB can be used safely in the pre-operative diagnosis of breast cancer and appropriate treatment planning. However, since CB may not represent the entire tumor, final decision for histologic type and grade should be made on EM. Internal or external controls should be used during IHC. If there is a discordance between histological type, grade, HRs, and HER2 status, especially in triple negative cases, these studies should also be repeated in EM.

Peer-review: Externally peer-reviewed.

Conflict of Interest: All authors declared no conflict of interest.

Ethics Committee Approval: The study was approved by the Istanbul University-Cerrahpaşa, Cerrahpasa Faculty of Medicine Ethics Committee (No: A-36, Date: 02/09/2014).

Financial Support: None declared.

Authorship contributions: Concept – E.D.O., H.D., Ş.İ.; Design – E.D.O., H.D., Ş.İ.; Supervision – E.D.O., H.D., Ş.İ.; Funding – None; Materials – E.D.O., Ş.İ.; Data collection and/or processing – E.D.O., Ş.İ.; Data analysis and/or interpretation – E.D.O., Ş.İ.; Literature search – E.D.O., Ş.İ.; Writing – E.D.O., H.D., Ş.İ.; Critical review – E.D.O., H.D., Ş.İ.

References

- 1. Siegel R, Naishadham D, Jemal A. Cancer statistics, 2013. CA Cancer J Clin 2013;63(1):11–30.
- Theriault RL, Carlson RW, Allred C, Anderson BO, Burstein HJ, Edge SB, et al; National Comprehensive Cancer Network. Breast cancer, version 3.2013: featured updates to the NCCN guidelines. J Natl Compr Canc Netw 2013;11(7):753–60; quiz 761.
- 3. Litherland JC, Evans AJ, Wilson AR, Kollias J, Pinder SE, Elston CW, et al. The impact of core-biopsy on preoperative diagnosis rate of screen detected breast cancers. Clin Radiol 1996;51(8):562–5.
- Rakha EA, Ellis IO. An overview of assessment of prognostic and predictive factors in breast cancer needle core biopsy specimens. J Clin Pathol 2007;60(12):1300-6.
- Park SY, Kim KS, Lee TG, Park SS, Kim SM, Han W, et al. The accuracy of preoperative core biopsy in determining histologic grade, hormone receptors, and human epidermal growth factor receptor 2 status in invasive breast cancer. Am J Surg 2009;197(2):266–9.
- Richter-Ehrenstein C, Müller S, Noske A, Schneider A. Diagnostic accuracy and prognostic value of core biopsy in the management of breast cancer: a series of 542 patients. Int J Surg Pathol 2009;17(4):323–6.
- Crowe JP Jr, Patrick RJ, Rybicki LA, Grundfest SF, Kim JA, Lee KB, et al. Does ultrasound core breast biopsy predict histologic finding on excisional biopsy? Am J Surg 2003;186(4):397–9.
- Zhu S, Wu J, Huang O, He J, Zhu L, Li Y, et al. clinicopathological features and disease outcome in breast cancer patients with hormonal receptor discordance between core needle biopsy and following surgical sample. Ann Surg Oncol 2019;26(9):2779–86.
- 9. Ough M, Velasco J, Hieken TJ. A comparative analysis of core needle biopsy and final excision for breast cancer: histology and marker expression. Am J Surg 2011;201(5):692–4.
- 10. Badoual C, Maruani A, Ghorra C, Lebas P, Avigdor S, Michenet P. Pathological prognostic factors of invasive breast carcinoma in ultrasound-guided large core

biopsies-correlation with subsequent surgical excisions. Breast 2005;14(1):22-7.

- 11. Burge CN, Chang HR, Apple SK. Do the histologic features and results of breast cancer biomarker studies differ between core biopsy and surgical excision specimens? Breast 2006;15(2):167–72.
- 12. Greer LT, Rosman M, Mylander WC, Hooke J, Kovatich A, Sawyer K, et al. Does breast tumor heterogeneity necessitate further immunohistochemical staining on surgical specimens? J Am Coll Surg 2013;216(2):239–51.
- 13. Lorgis V, Algros MP, Villanueva C, Chaigneau L, Thierry-Vuillemin A, Nguyen T, et al. Discordance in early breast cancer for tumour grade, estrogen receptor, progesteron receptors and human epidermal receptor-2 status between core needle biopsy and surgical excisional primary tumour. Breast 2011;20(3):284–7.
- 14. Uy GB, Laudico AV, Carnate JM Jr, Lim FG, Fernandez AM, Rivera RR, et al. Breast cancer hormone receptor assay results of core needle biopsy and modified radical mastectomy specimens from the same patients. Clin Breast Cancer 2010;10(2):154–9.
- 15. Rakha EA, Allison KH, Ellis IO, Horii R, Masuda S, Penault-Llorca F, et al. Invasive breast carcinoma. In: Allison KH, Brogi E, Ellis IO, Fox SB, Morris EA, Sahin A, editors. WHO Classification of Tumours. 5th ed. Breast Tumours. Lyon: IARC; 2019. p. 82–138.
- 16. Elston CW, Ellis IO. Pathological prognostic factors in breast cancer. I. The value of histological grade in breast cancer: experience from a large study with longterm follow-up. Histopathology 2002;41:154–61.
- 17. Fitzgibbons PL, Dillon DA, Alsabeh R, Berman MA, Hayes DF, Hicks DG, et al. Template for reporting results of biomarker testing of specimens from patients with carcinoma of the breast. Arch Pathol Lab Med 2014;138:595–601.
- 18. Wolff AC, Hammond ME, Hicks DG, Dowsett M, McShane LM, Allison KH, et al; American Society of Clinical Oncology; College of American Pathologists. Recommendations for human epidermal growth factor receptor 2 testing in breast cancer: American Society of Clinical Oncology/College of American Pathologists clinical practice guideline update. Arch Pathol Lab Med 2014;138(2):241–56.
- 19. Dawson-Saunders B, Trapp Robert G. Research questions about two seperate or independent groups. In: Dawson-Saunders B, Trapp Robert G, editors. Basic & Clinical Biostatistic. New York: Lange Medical Books / McGraw-Hill; 2004. p. 134–62.
- 20. Verkooijen HM; Core Biopsy After Radiological Localisation (COBRA) Study Group. Diagnostic accuracy of stereotactic large-core needle biopsy for nonpalpable breast disease: results of a multicenter prospective study with 95% surgical confirmation. Int

J Cancer 2002;99(6):853–9.

- 21. Verkooijen HM, Peeters PH, Buskens E, Koot VC, Borel Rinkes IH, Mali WP, et al. Diagnostic accuracy of large-core needle biopsy for nonpalpable breast disease: a meta-analysis. Br J Cancer 2000;82(5):1017–21.
- 22. Goldhirsch A, Winer EP, Coates AS, Gelber RD, Piccart-Gebhart M, Thürlimann B, et al; Panel members. Personalizing the treatment of women with early breast cancer: highlights of the St Gallen International Expert Consensus on the Primary Therapy of Early Breast Cancer 2013. Ann Oncol 2013;24(9):2206–23.
- 23. Early Breast Cancer Trialists' Collaborative Group. Relevance of breast cancer hormone receptors and other factors to the efficacy of adjuvant tamoxifen: patient-level meta-analysis of randomised trials. Lancet 2011;378(9793):771–84.
- 24. Slamon D, Eiermann W, Robert N, Pienkowski T, Martin M, Press M, et al; Breast Cancer International Research Group. Adjuvant trastuzumab in HER2-positive breast cancer. N Engl J Med 2011;365(14):1273–83.
- 25. Early Breast Cancer Trialists' Collaborative Group (EBCTCG), Peto R, Davies C, Godwin J, Gray R, Pan HC, et al. Comparisons between different polychemotherapy regimens for early breast cancer: meta-analyses of long-term outcome among 100,000 women in 123 randomised trials. Lancet 2012;379(9814):432–44.
- 26. Hammond ME, Hayes DF, Dowsett M, Allred DC, Hagerty KL, Badve S, et al. American Society of Clinical Oncology/College of American Pathologists guideline recommendations for immunohistochemical testing of estrogen and progesterone receptors in breast cancer. J Clin Oncol 2010;28:2784–95.
- 27. Asogan AB, Hong GS, Arni Prabhakaran SK. Concordance between core needle biopsy and surgical specimen for oestrogen receptor, progesterone receptor and human epidermal growth factor receptor 2 status in breast cancer. Singapore Med J 2017;58(3):145–9.
- 28. Qiu J, Kulkarni S, Chandrasekhar R, Rees M, Hyde K, Wilding G, et al. Effect of delayed formalin fixation on estrogen and progesterone receptors in breast cancer: a study of three different clones. Am J Clin Pathol 2010;134(5):813–9.

- 29. Yildiz-Aktas IZ, Dabbs DJ, Bhargava R. The effect of cold ischemic time on the immunohistochemical evaluation of estrogen receptor, progesterone receptor, and HER2 expression in invasive breast carcinoma. Mod Pathol 2012;25(8):1098–105.
- Werner M, Chott A, Fabiano A, Battifora H. Effect of formalin tissue fixation and processing on immunohistochemistry. Am J Surg Pathol 2000;24(7):1016–9.
- 31. Douglas-Jones AG, Collett N, Morgan JM, Jasani B. Comparison of core oestrogen receptor (ER) assay with excised tumour: intratumoral distribution of ER in breast carcinoma. J Clin Pathol 2001;54(12):951–5.
- 32. Zidan A, Christie Brown JS, Peston D, Shousha S. Oestrogen and progesterone receptor assessment in core biopsy specimens of breast carcinoma. J Clin Pathol 1997;50(1):27–9.
- 33. Paik S, Bryant J, Tan-Chiu E, Romond E, Hiller W, Park K, et al. Real-world performance of HER2 testing--National Surgical Adjuvant Breast and Bowel Project experience. J Natl Cancer Inst 2002;94(11):852–4.
- 34. Roche PC, Suman VJ, Jenkins RB, Davidson NE, Martino S, Kaufman PA, et al. Concordance between local and central laboratory HER2 testing in the breast intergroup trial N9831. J Natl Cancer Inst 2002;94(11):855–7.
- 35. Usami S, Moriya T, Amari M, Suzuki A, Ishida T, Sasano H, et al. Reliability of prognostic factors in breast carcinoma determined by core needle biopsy. Jpn J Clin Oncol 2007;37(4):250–5.
- 36. Marusyk A, Almendro V, Polyak K. Intra-tumour heterogeneity: a looking glass for cancer? Nat Rev Cancer 2012;12(5):323–34
- 37. Mueller-Holzner E, Fink V, Frede T, Marth C. Immunohistochemical determination of HER2 expression in breast cancer from core biopsy specimens: a reliable predictor of HER2 status of the whole tumor. Breast Cancer Res Treat 2001;69(1):13–9.
- 38. Shousha S, Peston D, Amo-Takyi B, Morgan M, Jasani B. Evaluation of automated silver-enhanced *in situ* hybridization (SISH) for detection of HER2 gene amplification in breast carcinoma excision and core biopsy specimens. Histopathology 2009;54(2):248–53.